







Subcutaneous Fat Necrosis of the Newborn

Pearls

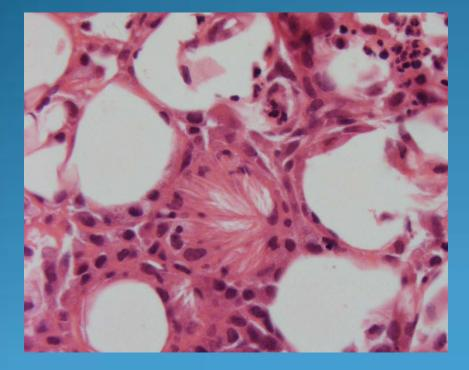

- Spindle-shaped clefts in adipocytes
 Giant cells
- May have neutrophils and necrosis